

neurochirurgie

Wouter van Furth

Neurochirurg

LUMC



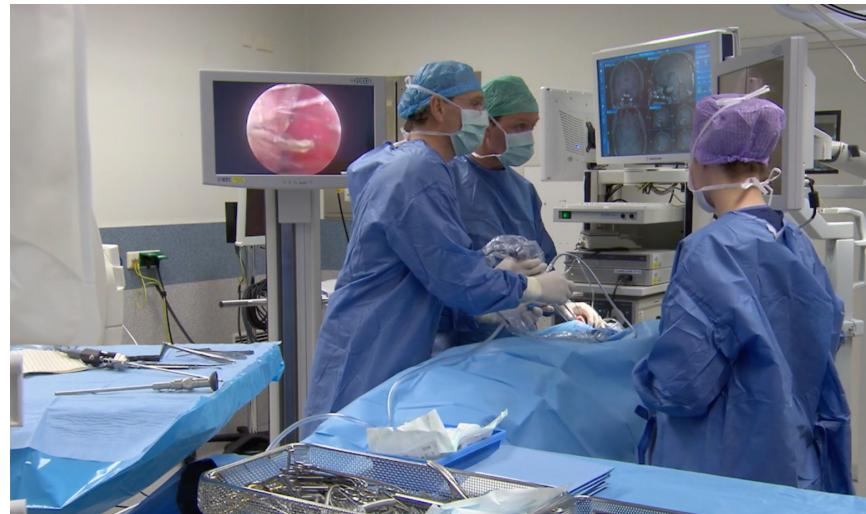

behandelmogelijkheden



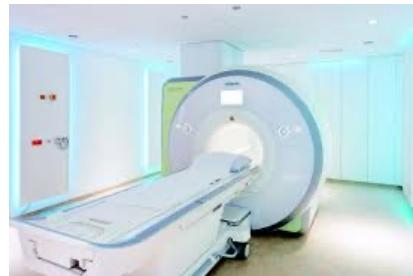

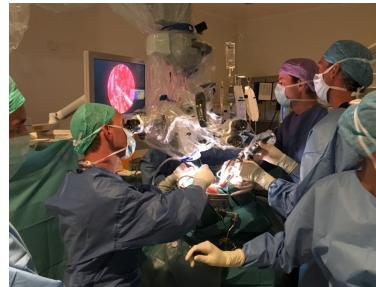

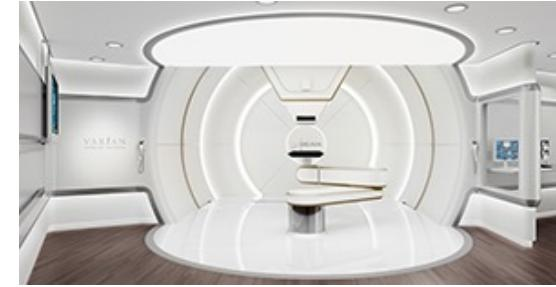

hypofyseoperaties

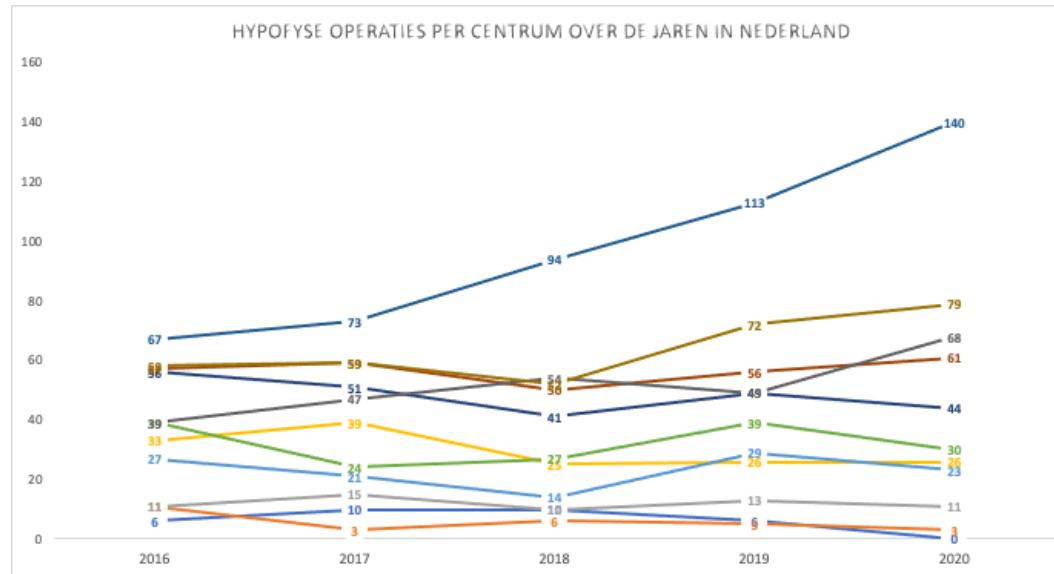

stroomdiagram

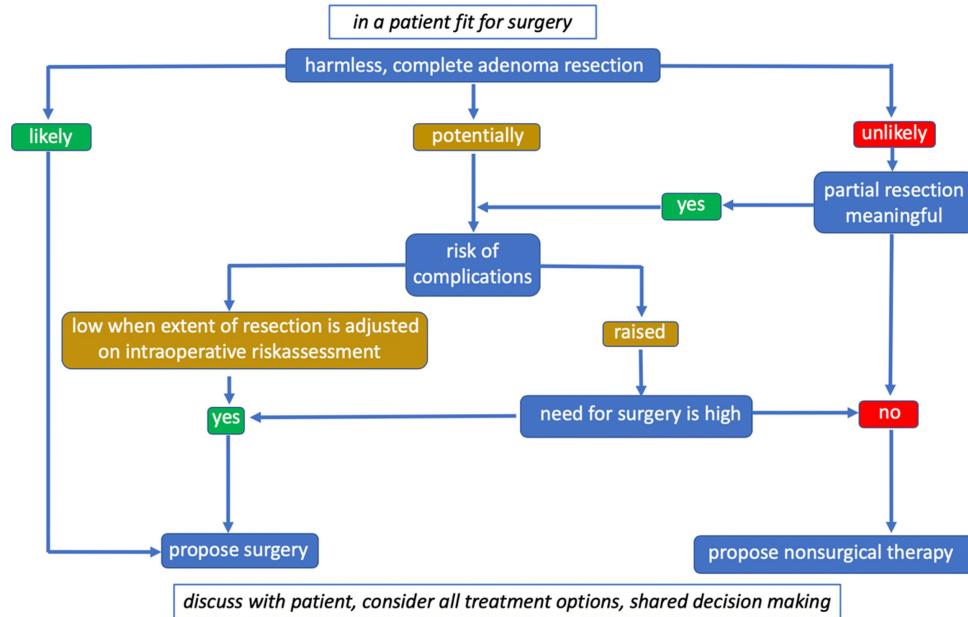

functionele MRI

a. T_{1w} MRI (pre -contrast) b. T_{1w} MRI (post -contrast) c. Met-PET/MRI



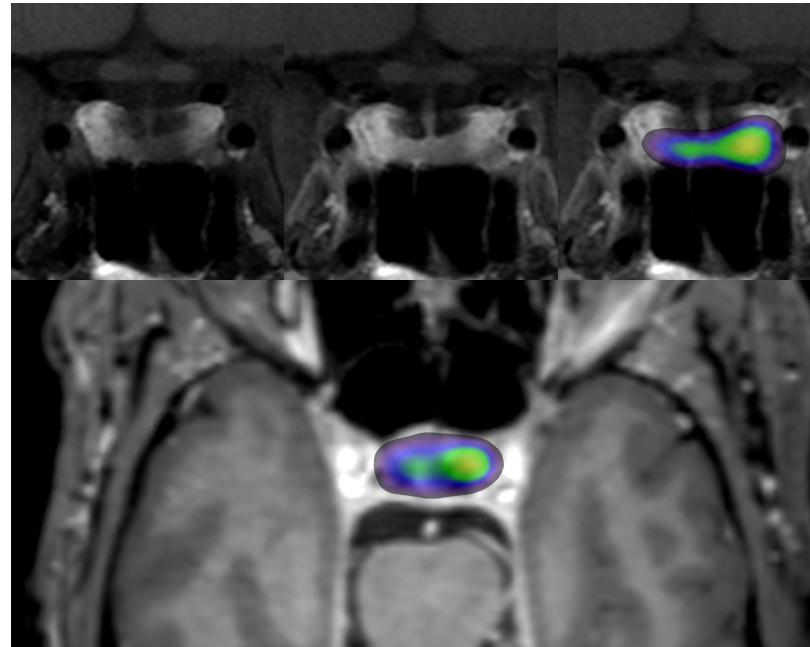

prolactinoom



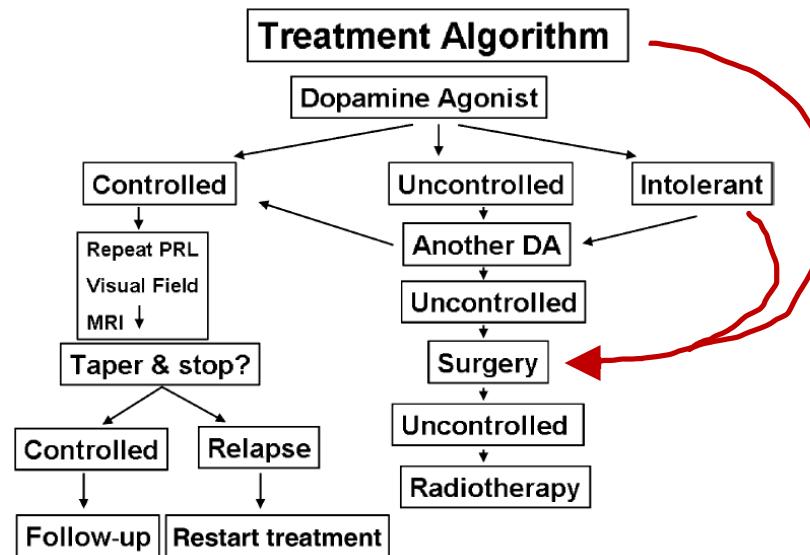

- 68 jarige man met macroadenoom



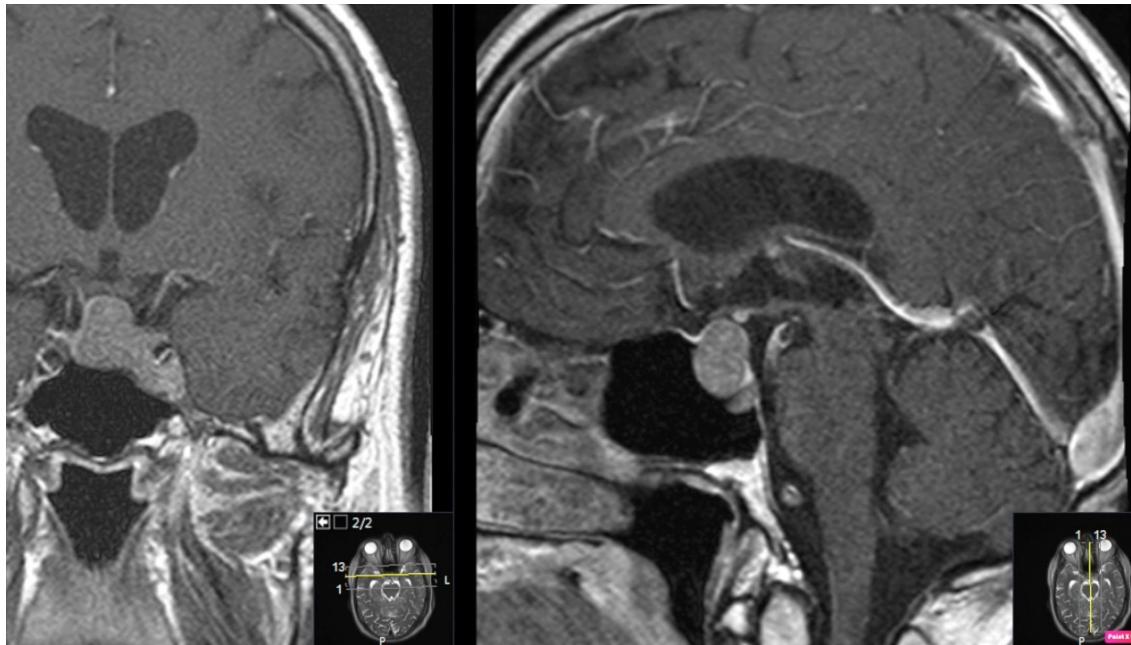

- 17 jarige jongen met prolactinoom (1520 ug/L)



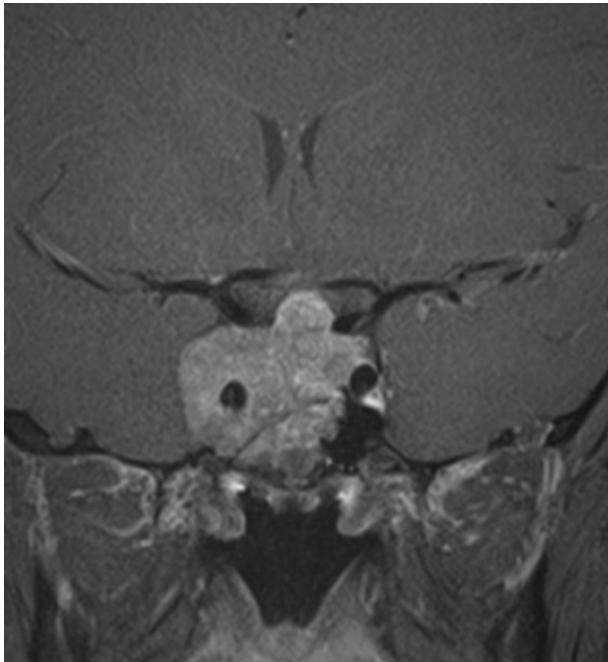

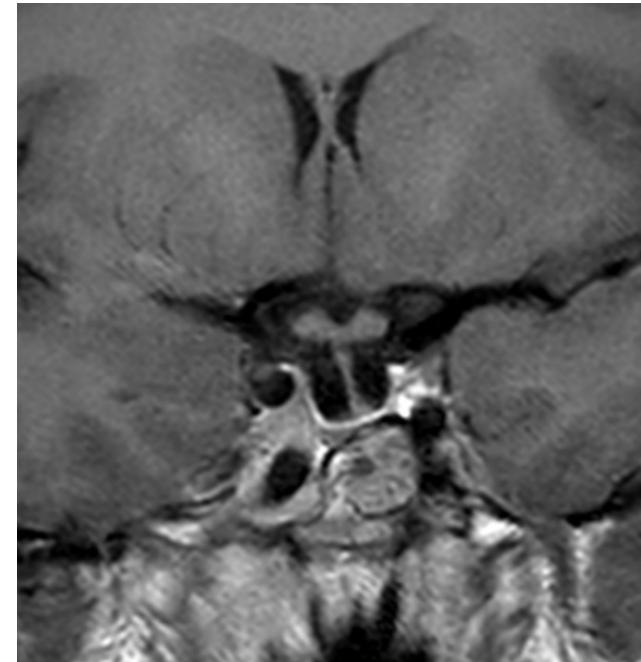

neurochirurgie en radiotherapie

samen sterk

